

RESEARCH

Open Access



The impact of positron emission tomography on primary tumour delineation and dosimetric outcome in intensity modulated radiotherapy of early T-stage nasopharyngeal carcinoma

Vincent W. C. Wu^{1*}, Wan-shun Leung^{1,2}, Kwun-lam Wong¹, Ying-kit Chan¹, Wing-lam Law¹, Wing-kwan Leung¹ and Yat-long Yu¹

Abstract

Background: In intensity modulated radiotherapy (IMRT) of nasopharyngeal carcinoma (NPC), accurate delineation of the gross tumour volume (GTV) is important. Image registration of CT and MRI has been routinely used in treatment planning. With recent development of positron emission tomography (PET), the aims of this study were to evaluate the impact of PET on GTV delineation and dosimetric outcome in IMRT of early stage NPC patients.

Methods: Twenty NPC patients with T1 or T2 disease treated by IMRT were recruited. For each patient, 2 sets of NP GTVs were delineated separately, in which one set was performed using CT and MRI registration only (GTV_{CM}), while the other set was carried out using PET, CT and MRI information (GTV_{CMP}). A 9-field IMRT plan was computed based on the target volumes generated from CT and MRI (PTV_{CM}). To assess the geometric difference between the GTV_{CM} and GTV_{CMP}, GTV volumes and DICE similarity coefficient (DSC), which measured the geometrical similarity between the two GTVs, were recorded. To evaluate the dosimetric impact, the D_{max} , D_{min} , D_{mean} and D_{95} of PTVs were obtained from their dose volume histograms generated by the treatment planning system.

Results: The overall mean volume of GTV_{CMP} was greater than GTV_{CM} by 4.4 %, in which GTV_{CMP} was slightly greater in the T1 group but lower in the T2 group. The mean DSC of the whole group was 0.79 ± 0.05 . Similar mean DSC values were also obtained from the T1 and T2 groups separately. The dosimetric parameters of PTV_{CM} fulfilled the planning requirements. When applying this plan to the PTV_{CMP}, the average D_{min} (56.9 Gy) and D_{95} (68.6 Gy) of PTV_{CMP} failed to meet the dose requirements and demonstrated significant differences from the PTV_{CM} ($p = 0.001$ and 0.016 respectively), whereas the doses to GTV_{CMP} did not show significant difference with the GTV_{CM}.

Conclusion: In IMRT of early stage NPC, PET was an important imaging modality in radiotherapy planning so as to avoid underdosing the PTV, although its effect on GTV delineation was not significant. It was recommended that PET images should be included in the treatment planning of NPC patients.

Abbreviations: CT, Computed tomography; CTV, Clinical target volume; D_{max} , Maximum dose; D_{min} , Minimum dose; DSC, DICE similarity coefficient; DVH, Dose volume histogram; GTV, Gross tumour volume; IMRT, Intensity modulated radiotherapy; MLC, Multileaf collimator; MRI, Magnetic resonance imaging; NPC, Nasopharyngeal carcinoma; PET, Positron emission tomography; PRV, Planning organ at risk volume; PTV, Planning target volume

* Correspondence: htvinwu@polyu.edu.hk

¹Department of Health Technology & Informatics, Hong Kong Polytechnic University, Hung Hom, Hong Kong

Full list of author information is available at the end of the article



Background

Intensity modulated radiotherapy (IMRT) is now routinely used to treat nasopharyngeal carcinoma (NPC) because of its better dose conformity and steeper dose gradient at the boundary of target volume. Several dosimetric studies have proven that IMRT could improve the dose coverage to the target volume with relatively lower dose to the organs at risk (OARs) [1, 2]. Accurate delineation of the gross tumour volume (GTV) becomes more important in order to deliver effective dose coverage to the tumour [3, 4]. It is because a slight discrepancy in target delineation may cause underdose of the target volume and/or overdose of the adjacent normal tissues leading to uncontrolled primary tumour or unexpected toxicities [5, 6]. To improve the accuracy of target delineation, combining the findings from different imaging modalities has been introduced in radiotherapy, which can provide more comprehensive information about the tumour extension. Because of this, image registration between computed tomography (CT) and magnetic resonance imaging (MRI) has been routinely performed for the target delineation in NPC cases in local oncology departments. The complementary roles of these two modalities are that CT provides the geometry and electron density of the anatomical structures for radiotherapy localization and treatment planning while MRI is good at differentiating malignant tumour from soft tissues [7]. The combination of CT and MRI in target delineation of NPC patients has been proven to be useful in defining the extension of tumour involvement [8].

Apart from these imaging modalities, positron emission tomography (PET) has recently emerged as a valuable imaging modality in oncology due to its unique functional imaging property which can detect early malignant changes of cells [9]. The current clinical applications of PET in oncology include diagnosis and staging. Despite PET images have lower spatial resolution, it has the potential to further improve target delineation when registered with CT or MRI images and some positive results of PET in tumours of the thoracic region have been reported [10–12]. For target delineation of head and neck cancers, the benefit of PET is still controversial [7, 13], especially when this modality introduces radiation dose to staff and is relatively more expensive. Therefore, the aims of this study were to evaluate the impact of PET on GTV delineation in IMRT of NPC patients and identify if there was any significant dosimetric change in the target volumes after including it in the treatment planning process.

Methods

Twenty adult NPC patients with early T-stages (T1 and T2 according to AJCC 2007) treated by IMRT were retrospectively recruited. The reason for excluding high T-stages was because these tumours usually presented

with bony infiltration, of which PET was known to have a poorer sensitivity [14]. Ethics approval was obtained from the local hospital and associated institution. All patients underwent imaging of the head and neck region by CT, MRI and PET. The CT and PET were taken in the same treatment position, whereas the MRI scan was carried out with the patient in normal supine head straight position. At the PET-CT unit, the patient was injected with ^{18}F -FDG about 45 min before the scan. Immobilisation was applied using the tailor-made thermoplastic shell. After taking the topogram, which helped to define the scanning range from the vertex to the upper chest level, CT acquisition with slice thickness of 2.5 mm was performed. This was then followed by the PET acquisition which covered the same scan range of CT. The GTV delineation based on all the three imaging modalities (GTV_{CMP}) was carried out following the protocol of local department which was referenced from the International Commission on Radiation Units and Measurement Reports 50 and 62 guidelines [15, 16]. Registration of CT and PET images were first conducted, and the result was then co-registered with the MRI through rigid registration using the MIM software (Version 6.3.4, MIM Software Inc., US). The final GTV was then delineated on the CT images based on the information obtained from the PET-MRI-CT registration. Another GTV was delineated using registered images of CT and MRI only (GTV_{CM}) which was performed using the same MIM software based on the same target delineation protocol by a different clinician who was blinded to the GTV_{CMP} . An example of GTV delineation by the two methods is shown in Fig. 1. A routine IMRT treatment which consisted of 9 equal spaced IM beams with 6 MV and dynamic multileaf collimators (MLC) was then computed using GTV_{CM} as the only target with the GTV_{CMP} and PTV_{CMP} being switched off. 70 Gy in 35 fractions was prescribed to the PTV which was created by adding 1 cm to the GTV. PTV_{CM} was created from GTV_{CM} while PTV_{CMP} was created from GTV_{CMP} . The dose requirements of the target volume were that at least 70 Gy should cover 95 % of PTV and 100 % of GTV. The organs at risks (OARs) were delineated and planning organs at risk volume (PRVs) were created for the more critical structures such as brain stem, spinal cord and optic chiasm by adding 1 mm in all directions. The planning objectives and dose constraints of the targets and OARs were based on the local planning protocol which was referenced from the Radiation Therapy Oncology Group (RTOG) 0225 protocol.

For each patient, the GTV_{CMP} and GTV_{CM} volumes were recorded. DICE similarity coefficient (DSC), which was generated by the MIM software, was used to evaluate the geometrical difference between GTV_{CMP}

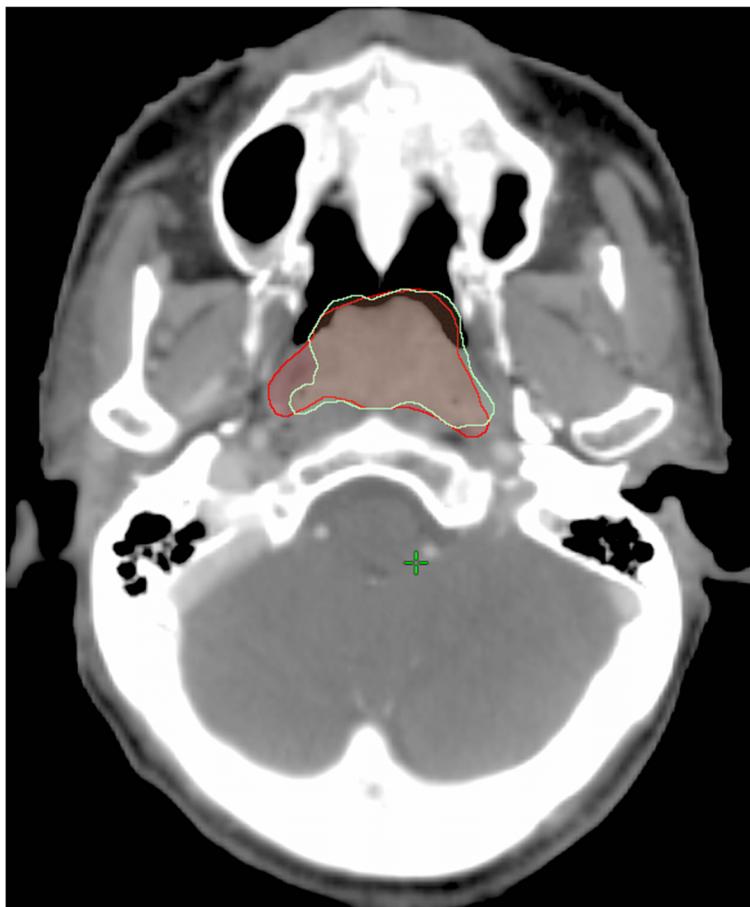

Fig. 1 An example of difference in GTV delineation between GTV_{CM} (Red) and GTV_{CMP} (Green)

and GTV_{CM}. DSC was defined by $(V_p, V_1) = 2|V_p \cap V_1| / (|V_p| + |V_1|)$, where V_p and V_1 were the volumes of GTV_{CMP} and GTV_{CM} respectively and \cap was the intersection. A value of 1.0 would indicate perfect volume match between the two GTVs, whereas 0 would imply no overlapping of volume exist. For dosimetric analysis of the target volume, PTV was the main focus apart from GTV because PTV dose would be more clinically relevant and expected to demonstrate more obvious difference between the two delineation methods. The

Table 1 Stage distribution of the sample group (n = 20)

Staging ^a	No (%)
T1N0M0	2 (10 %)
T1N1M0	5 (25 %)
T1N2M0	5 (25 %)
T2N0M0	3 (15 %)
T2N1M0	2 (10 %)
T2N2M0	1 (5 %)
T2N3M0	2 (10 %)

^aAmerican Joint Committee on Cancer 2007 staging system

maximum (D_{max}), minimum (D_{min}), mean doses (D_{mean}), and dose received by 95 % volume (D_{95}) of PTV; and D_{max} , D_{min} , and D_{mean} of GTV were obtained from the their respective dose volume histograms. The average values of volumetric and dosimetric parameters from each delineation method were calculated for comparison. Furthermore, the difference in GTV geometry between T1 and T2 patient groups were also evaluated. All data were tested for the normality by Shapiro-Wilk test. Paired t-test or Wilcoxon signed-rank test was used to compare the differences between the two delineation methods depending on the normality of data, whereas Mann–Whitney U test was used to compare the differences between T1 and T2 patient

Table 2 Volume comparison between GTV_{CM} and GTV_{CMP}

Group	GTV (cm ³)		Wilcoxon signed-rank test p value
	GTV _{CM} (Mean ± SD)	GTV _{CMP} (Mean ± SD)	
T1 (n = 12)	9.8 ± 3.7	11.5 ± 5.5	0.329
T2 (n = 8)	21.9 ± 8.7	19.4 ± 4.9	0.591
All (n = 20)	12.9 ± 7.7	13.5 ± 6.5	0.232

Table 3 DICE similarity coefficient (DSC) results by comparing GTV_{CM} and GTV_{CMP}

Group	DSC		Mann-Whitney U test
	Mean ± SD		<i>p</i> value
T1 (<i>n</i> = 12)	0.79 ± 0.05		0.691
T2 (<i>n</i> = 8)	0.78 ± 0.04		
All (<i>n</i> = 20)	0.79 ± 0.05		

groups. All statistical tests were performed using Statistical Package for Social Science (SPSS) version 22 (IBM).

Results

Sixty percent of patients (*n* = 12) presented with T-1 stage and 40 % of them were T2 (Table 1). The mean GTV and PTV volumes of the T2 group were greater than those of T1 group by 55 % and 40 % respectively.

With regard to the GTV geometry generated by the two delineation methods, the overall mean GTV_{CMP} was greater than GTV_{CM} (13.5 cm³ vs 12.9 cm³) and their difference did not reach statistical significance (*p* = 0.232) (Table 2). The GTV_{CMP} was slightly greater in the T1 group but lower in the T2 group. The mean DSC value of the whole group obtained by comparing the volumes of GTV_{CMP} and GTV_{CM} was 0.79 ± 0.05 (Table 3). Similar mean DSC values were also obtained from the T1 and T2 groups separately, and there was no significant difference between these two T-stage groups (*p* = 0.691).

For all treatment plans, the doses to the OARs met the dose requirements as stipulated in the planning protocol. Since the plans were computed based on PTV_{CM}, the dosimetric parameters of PTV_{CM} (including those of GTV_{CM}) fulfilled the planning requirements, in which at least 95 % of PTV received 70 Gy, and the *D*_{max} and *D*_{min} were kept below 77 Gy and above 63 Gy respectively. When applying this plan to the PTV_{CMP}, the *D*_{min} (56.9 Gy) and *D*₉₅ (68.6 Gy) of PTV_{CMP} failed to meet the above-stated dose requirements and demonstrated significant differences from the PTV_{CM} (*p* = 0.001 and 0.016 respectively) (Table 4). The difference in target dose coverage between PTV_{CMP} and PTV_{CM} was also demonstrated by their average DVHs

(Fig. 2). Nevertheless, the doses to GTV_{CMP} did not show significant difference with the GTV_{CM}.

Discussion

As far as volumetric analysis of the GTV was concerned, the current study revealed that there was only mild impact of PET on GTV delineation for the early stage primary NP tumour. The volume differences between GTV_{CM} and GTV_{CMP} were not significant with an overall mean difference of about 4.4 %. Previous studies on moderate to late stages (II to IV) head and neck cancers reported that there was a decrease in GTV volume delineation with PET when compared to those with either CT or MRI [17, 18]. Our study showed similar result for the T2 cases but the difference was not significant. In addition, as the overall mean DSC of GTV between the two delineation methods was close to 0.8, it indicated that the difference in GTV shape between the two delineation methods was not great. This implied that the introduction of PET did not lead to dramatic change of the GTV geometry. When comparing the results between the T1 and T2 groups, it was logical to see that the average GTV volume of T2 group was significant larger than that of the T1 group due to the relatively more extensive tumour invasion. However, when analysing the impact of PET on these two T-stage groups, they did not showed any obvious difference, which was reflected by the GTV volume and DSC comparisons. Since PET was a functional imaging tool and effective in detecting early malignant changes, it was able to pick up microscopic spread around the primary tumour which might not be detected by MRI or CT. Taking reference from other tumours [19–21], for early stage of NPC, the primary tumour was relatively small and the chance of extensive microscopic spread was lower compared to more advanced tumours. The contribution by PET to provide extra tumour information would not be much, and could be one of the reasons that resulted in a relatively mild change of GTV geometry.

Unlike the volumetric analysis results, the dosimetric impact of PET was more significant, especially on the PTV dose. Despite the GTV doses did not show significant difference between the two delineation methods, the *D*_{min} and

Table 4 Comparison of GTV and PTV doses between plans with and without PET in target delineation

	GTV			PTV		
	GTV _{CM}	GTV _{CMP}	<i>P</i> value*	PTV _{CM}	PTV _{CMP}	<i>P</i> value*
	Mean ± SD	Mean ± SD		Mean ± SD	Mean ± SD	
<i>D</i> _{min} (Gy)	70.7 ± 7.6	70.6 ± 5.7	0.895	67.9 ± 4.5	56.9 ± 6.6	0.001
<i>D</i> _{mean} (Gy)	72.2 ± 2.9	72.2 ± 3.7	0.796	72.2 ± 2.6	71.9 ± 1.2	0.369
<i>D</i> _{max} (Gy)	73.7 ± 2.2	73.7 ± 1.3	0.981	74.5 ± 2.9	74.4 ± 0.9	0.548
<i>D</i> ₉₅ (Gy)	–	–	–	71.1 ± 2.1	68.6 ± 2.6	0.016

*Wilcoxon signed-rank test



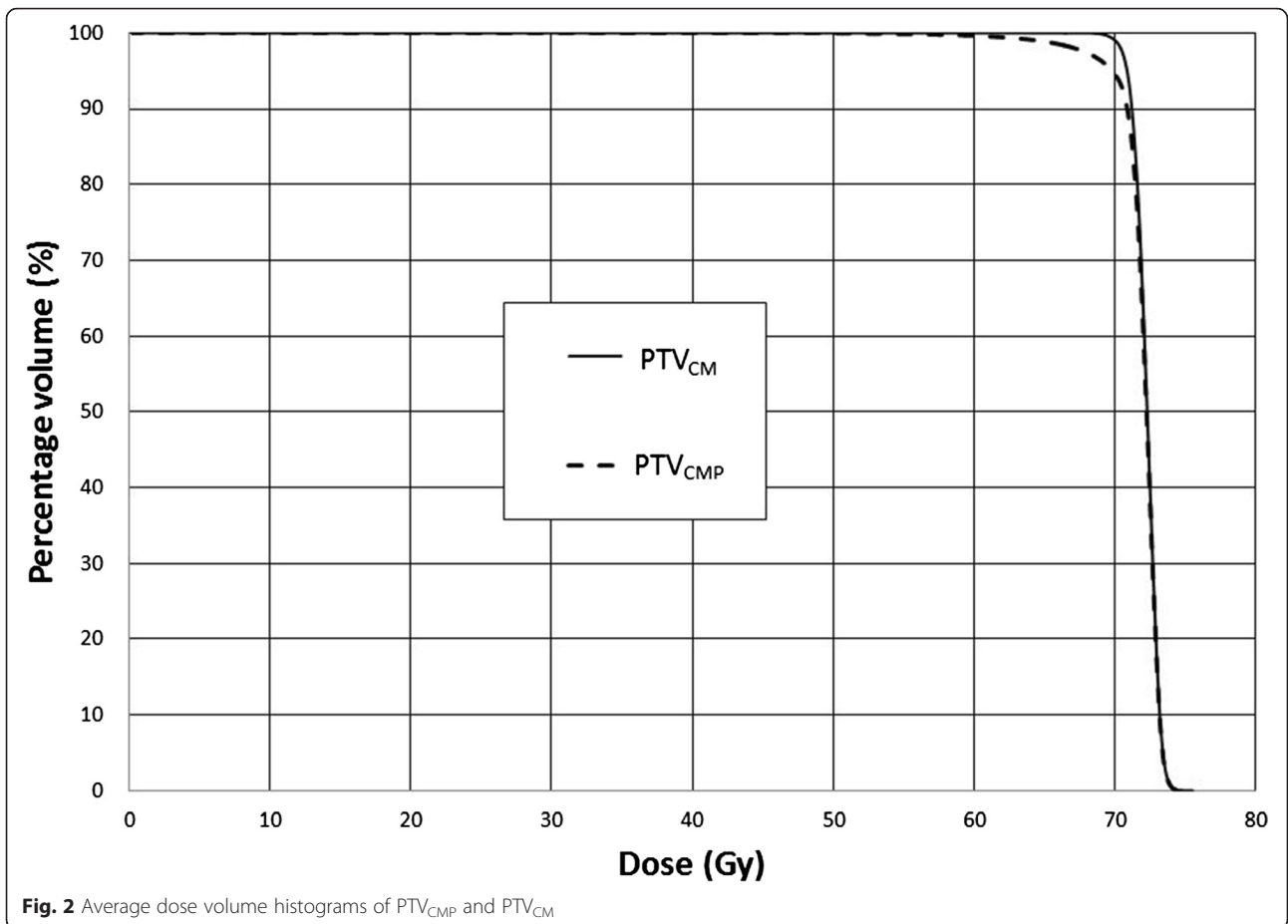

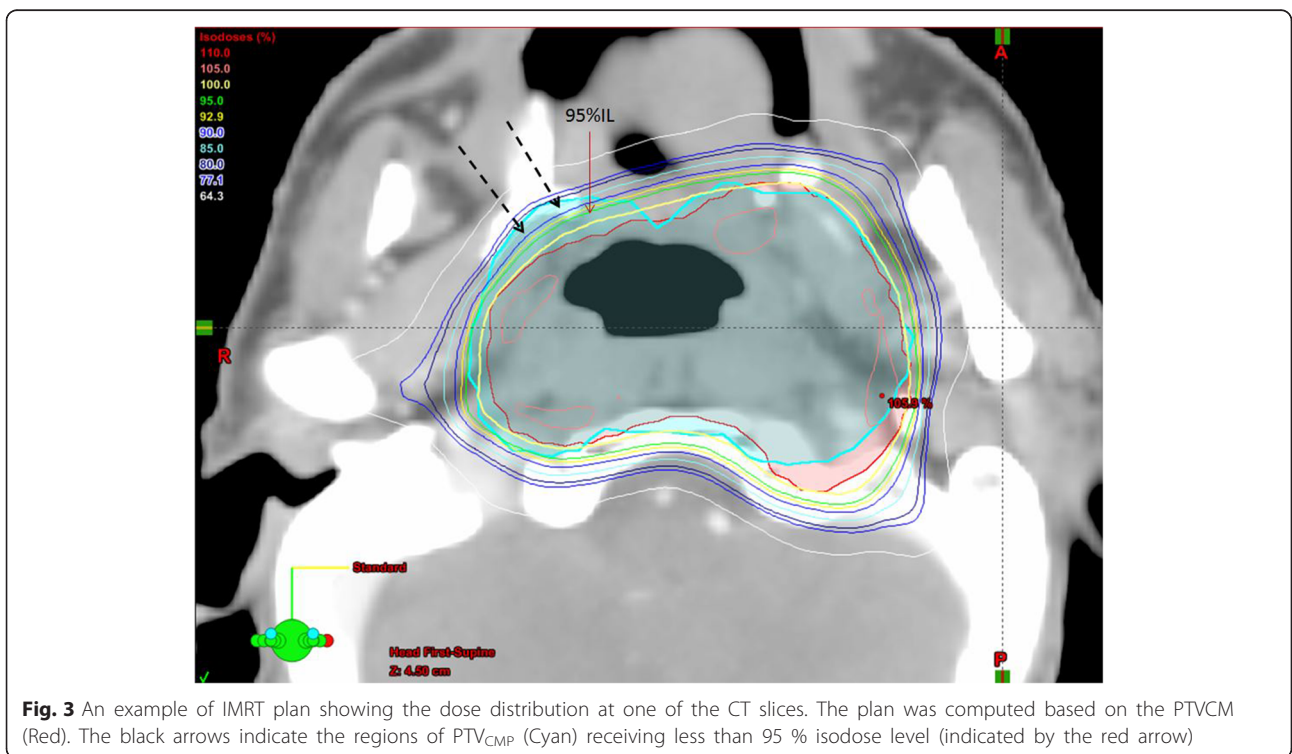

D_{95} of PTV_{CMP} were significantly lower than the PTV_{CM} and did not meet the dose requirement. This implied that there were distinct underdose regions in the PTV_{CMP} and might not be acceptable clinically. The reason for such difference in PTV coverage was because the discrepancy in target delineation was magnified in the PTV which was expanded from the GTV. After including the PET information, considerable portion of the PTV_{CMP} was found outside the original PTV_{CM} (Fig. 3). Since the treatment plan was computed according to the PTV_{CM} , these PTV_{CMP} regions outside PTV_{CM} would not be adequately covered by the prescribed dose (e.g. 95 % isodose level) and therefore might not receive adequate dose. The reason that this dosimetric difference did not appear in the GTV was because the volume of the GTVs was relatively small and so were their differences.

PET is a more expansive imaging modality that involves radiation exposure to radiographers during patient positioning. Its omission can be justified if there were no added value for radiotherapy treatment planning. In the radiotherapy of early stages of NPC, although the effect of PET on the overall GTV geometry was not significant, there was impact on the dose distribution of the PTV. Our study demonstrated the treatment plans produced just from the CT and MRI was not adequate to cover the PTV generated from CT, MRI and PET, which was believed to be the more accurately delineated target. Our result echoed the report from Graf et al. [22] who reported that PET had significant impact on stereotactic radiotherapy of malignant cranial based tumours. Though PET was reported to be less satisfactory in detecting bone infiltration, it is still worth to extend this study to the more extensive tumour so as to obtain a more comprehensive picture about the impact of PET on all NPC patients.

Conclusion

In IMRT of early stage NPC, in addition to CT and MRI, PET was an important imaging modality in radiotherapy planning so as to avoid underdosing the PTV, although its effect on GTV delineation was not significant. It was recommended that PET images should be included in the treatment planning for this group of NPC patients.

Acknowledgements

Clinical Oncology Department, Pamela Youde Nethersole Eastern Hospital, Hong Kong.

Funding

Not applicable (There was no funding source for this study).

Availability of data and materials

Materials in the manuscript are available by contacting the author at htvinuw@polyu.edu.hk.

Authors' contributions

WVCW led the design of the study, carried out target delineation, image registration, editing and submission of manuscript. KW, YC, WL, YY and W-KLeung involved in the design of the study, computation of treatment plans, collection

and analysis of data, and drafting of manuscript. W-Leung participated in the computation of treatment plans. All authors read and approved the final manuscript.

Competing interests

The authors declare that they have no competing interests.

Consent for publication

Not applicable.

Ethics approval and consent to participate

This study obtained ethics approval from the Ethics Committee of Hong Kong East Cluster, Hospital Authority (Ref: HKEC-2014-110).

Author details

¹Department of Health Technology & Informatics, Hong Kong Polytechnic University, Hung Hom, Hong Kong. ²Oncology Department, Princess Margaret Hospital, Kwai Chung, Hong Kong.

Received: 7 April 2016 Accepted: 13 August 2016

Published online: 24 August 2016

References

- Bahl A, Kapoor R, Tomar P, Singh OA, Gupta R, Sharma SC. Dosimetric comparison of doses to organs at risk using 3-D conformal radiotherapy versus intensity modulated radiotherapy in postoperative radiotherapy of perianillary cancers: implications for radiation dose escalation. *JOP*. 2013; 10(14):39–43.
- Koontz BF, Das S, Temple K, Bynum S, Catalano S, Koontz JJ, et al. Dosimetric and radiobiologic comparison of 3D conformal versus intensity modulated planning techniques for prostate bed radiotherapy. *Med Dosim*. 2009;34:256–60.
- Rasch C, Risbruch A, Remeijer P, Bos L, Hoogeman M, Van Herk M, et al. Irradiation of paranasal sinus tumors, a delineation and dose comparison study. *Int J Radiat Oncol Biol Phys*. 2002;52:120–7.
- Van de Steene J, Linthout N, de Mey J, Vinh-Hung V, Claessens C, Noppen M, et al. Definition of gross tumor volume in lung cancer: Inter-observer variability. *Radiother Oncol*. 2002;62:37–49.
- Brawer MK. Radiation Therapy Failure in Prostate Cancer Patients: Risk Factors and Methods of Detection. *Rev Urol*. 2002;4:S2–11.
- Li JX, Huang SM, Jiang XH, Ouyang B, Han F, Liu S, et al. Local failure patterns for patients with nasopharyngeal carcinoma after intensity-modulated radiotherapy. *Radiat Oncol*. 2014;9:87.
- Lai V, Khong PL. Updates on MR imaging and 18F-FDG PET/CT imaging in nasopharyngeal carcinoma. *Oral Oncol*. 2014;50:539–48.
- Manavis J, Sivridis L, Koukourakis MI. Nasopharyngeal carcinoma: the impact of CT-scan and of MRI on staging, radiotherapy treatment planning, and outcome of the disease. *Clin Imaging*. 2005;29:128–33.
- Jerusalem G, Hustinx R, Beguin Y, Fillet G. PET scan imaging in oncology. *Eur J Cancer*. 2003;39:1525–34.
- Aerts HJ, Bussink J, Oyen WJ, van Elmpot W, Folgering AM, Emans D, et al. Identification of residual metabolic-active areas within NSCLC tumours using a pre-radiotherapy FDG-PET-CT scan: A prospective validation. *Lung Cancer*. 2012;75:73–6.
- Lambrech M, Haustermans K. Clinical evidence on PET-CT for radiation therapy planning in gastro-intestinal tumors. *Radiother Oncol*. 2010;96:339–46.
- Vojtišek R, Mužik J, Slampa P, Budíková M, Hejsek J, Smolák P, et al. The impact of PET/CT scanning on the size of target volumes, radiation exposure of organs at risk, TCP and NTCP, in the radiotherapy planning of non-small cell lung cancer. *Rep Pract Oncol Radiother*. 2013;19:182–90.
- Nishioka T, Shiga T, Shirato H, Tsukamoto E, Tsuchiya K, Kato T, et al. Image fusion between 18FDG-PET and MRI/CT for radiotherapy planning of oropharyngeal and nasopharyngeal carcinomas. *Int J Radiat Oncol Biol Phys*. 2002;53:1051–7.
- Ghanem NA, Pache G, Lohrmann C, Brink I, Bley T, Kotter E, et al. MRI and 18FDG-PET in the assessment of bone marrow infiltration of the spine in cancer patients. *Eur Spine J*. 2007;16:1907–12.
- A. International Commission on Radiation Units and Measurements. ICRU Report 62. Prescribing, recording, and reporting photon beam therapy. Bethesda: ICRU; 1999.

16. B. International Commission on Radiation Units and Measurements. ICRU Report 83. Prescribing, recording, and reporting photon beam therapy. Bethesda: ICRU; 2010.
17. Daisne JF, Duprez T, Weynand B, Lonnew M, Hamoir M, Reyckler H, et al. Tumor volume in pharyngolaryngeal squamous cell carcinoma: comparison at CT, MR imaging, and FDG PET and validation with surgical specimen. *Radiology*. 2004;233:93–100.
18. Venkata MG, Rawat S, Choudhury P, Rajesh T, Rao S, Khullar P, et al. A quantitative comparison of gross tumour volumes delineated on [18F]-FDG PET-CT scan and CECT scan in head and neck cancers. *Indian J Nucl Med*. 2012;27:95–100.
19. Pawlik TM, Delman KA, Vauthey JN, Nagorney DM, Ng IO, Ikai I, Yamaoka Y, et al. Tumor size predicts vascular invasion and histologic grade: Implications for selection of surgical treatment for hepatocellular carcinoma. *Liver Transpl*. 2005;11:1086–92.
20. Kong TW, Piao X, Chang SJ, Paek J, Lee Y, Lee EJ, et al. A predictive model for parametrial invasion in patients with FIGO stage Ib cervical cancer: individualized approach for primary treatment. *Int J Gynecol Cancer*. 2016; 26:184–91.
21. Shimada Y, Saji H, Kato Y, Kudo Y, Maeda J, Yoshida K, et al. The frequency and prognostic impact of pathological microscopic vascular invasion according to tumor size in non-small cell lung cancer. *Chest*. 2016;149:775–85.
22. Graf R, Plotkin M, Nyuyki F, Wust P, Wurm R, Budach V, et al. Contribution of (18)F-Fluoro-ethyl-tyrosine positron emission tomography to target volume delineation in stereotactic radiotherapy of malignant cranial base tumours: first clinical experience. *Int J Mol Imaging*. 2012;2012:412585.

Submit your next manuscript to BioMed Central and we will help you at every step:

- We accept pre-submission inquiries
- Our selector tool helps you to find the most relevant journal
- We provide round the clock customer support
- Convenient online submission
- Thorough peer review
- Inclusion in PubMed and all major indexing services
- Maximum visibility for your research

Submit your manuscript at
www.biomedcentral.com/submit

